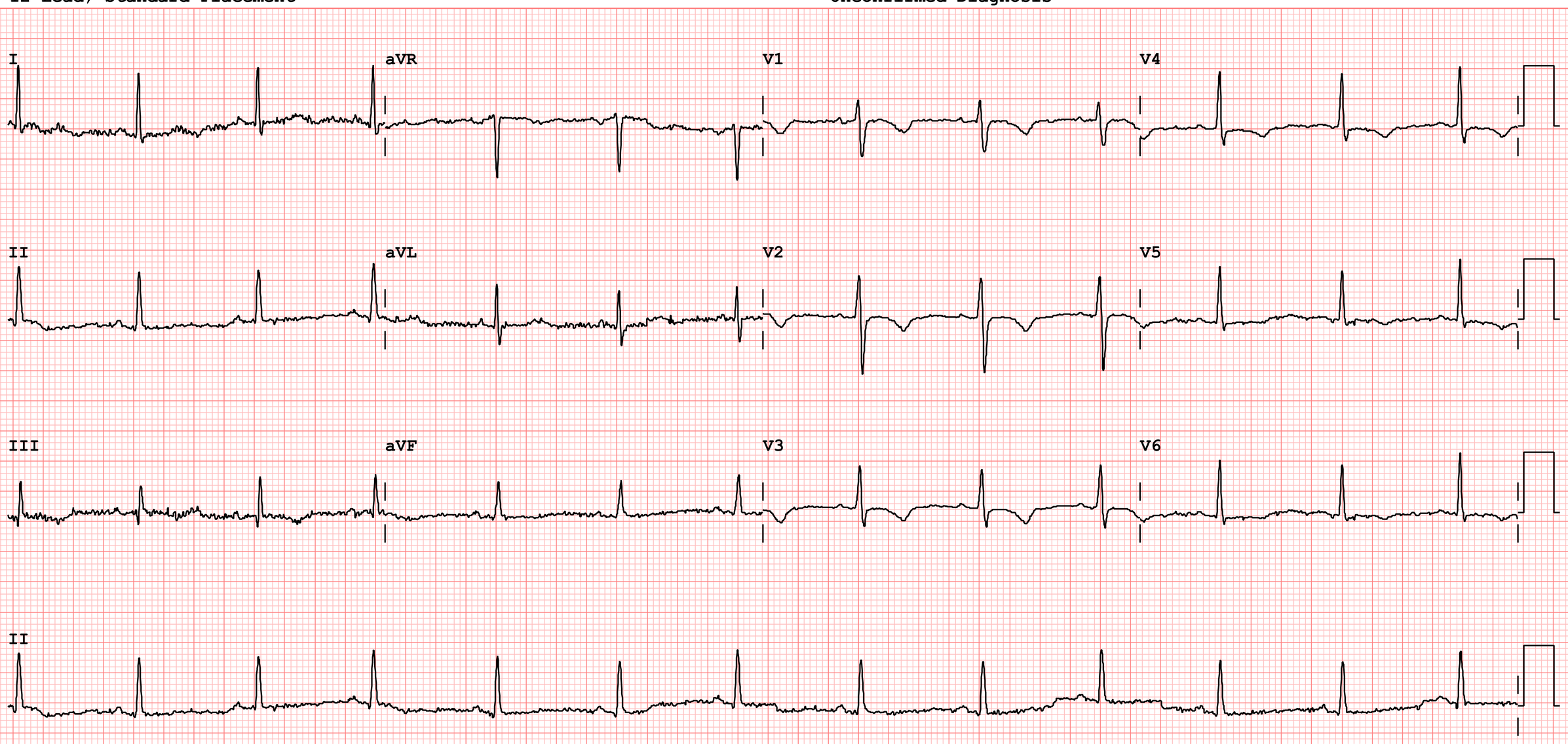
GUNE ARUNA 08/12/2020 11:09:09

45 Years Female SRINIVASA HEART CENTRE,HNK,WGL.

Rate	75	. SINUS RHYTHM	normal P axis, V-rate 50- 99
RR	800	. BORDERLINE INTRAVENTRICULAR CONDUCTION DELAY	QRSd >112mS
PR	135	. ABNORMAL T, CONSIDER ISCHEMIA, ANTERIOR LEADS	T <-0.20mV, V2-V4
QRSD	114		
QT	402		
QTcB	449		
QTcF	433		
--AXIS--			
P	24		
QRS	54		
T	-37		

- ABNORMAL ECG -

12 Lead; Standard Placement Unconfirmed Diagnosis



Device: Speed: 25 mm/sec Limb: 10 mm/mV Chest: 10.0 mm/mV F 60~ 0.15-150 Hz 100B CL P?